

EUROPEAN JOURNAL OF

# pd online

## PEDIATRIC DERMATOLOGY

*Ehlers-Danlos syndrome/  
Accidental bruising.* 68

*Pigmentary demarcation  
lines in two Chinese sis-  
ters.* 71

*Pseudoverrucous papules  
and nodules associated  
with epispadias and bifid  
clitoris.* 74

*Possible PHACES syn-  
drome.* 78

*Pilomatrixoma.* 82

*Oral propranolol in the  
treatment of infantile he-  
mangioma.* 86

*Giant condylomata accu-  
minata.* 91

*Lichen striatus: acquired  
dermatitis on a silent ne-  
vus.* 95

*Initial skin lesions in  
erythrokeratoderma variabilis.* 113

*Persistent inflammation  
in halo nevus.* 114



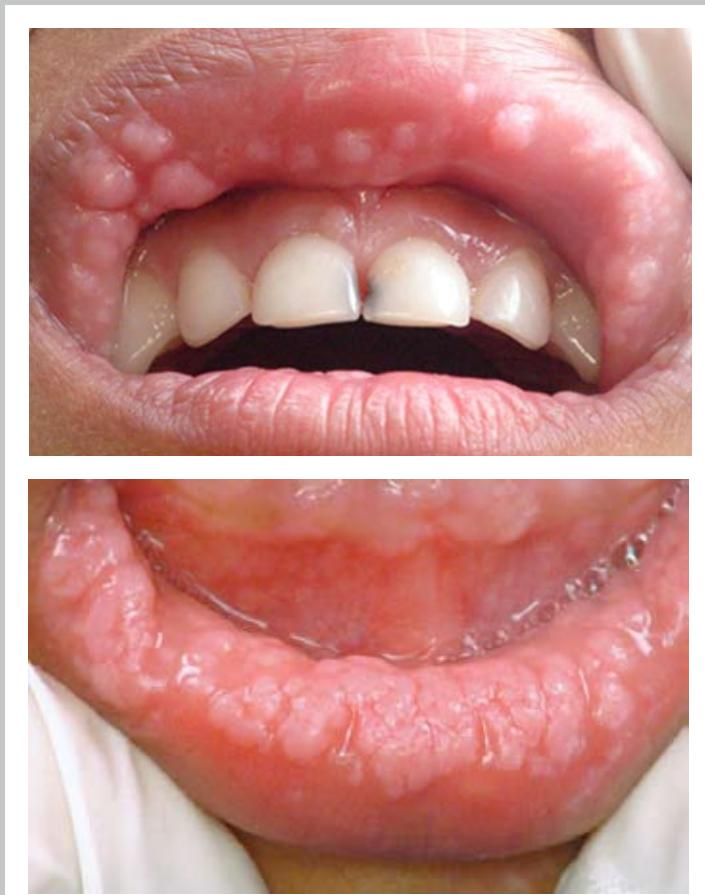

*Dermoscopic findings of  
nevus sebaceous.* 115

*Congenital smooth mu-  
scle hamartoma.* 116

*Acrolocated gloves and  
socks syndrome due to  
Parvovirus B19.* 117

*Multiple flat papules on  
the lips of children.* 118

*Topical KOH 5% for  
warts in children.* 120

*Allergic contact dermati-  
tis to topical excipients of  
propranolol.* 122

*Recurrent nodular vascu-  
litis.* 124

*Hypopigmentation due to  
clobetasol.* 125

*Mastocytoma with nega-  
tive Darier's sign.* 126

*Acquired cutaneous Lan-  
gerhans cell histiocyo-  
sis.* 127

*Game of the funnel.* 128

POST-GRADUATE JOURNAL OF  
THE EUROPEAN SOCIETY FOR  
PEDIATRIC DERMATOLOGY  
ISSN 2281 - 9649



vol. 24, 2014