

EUROPEAN JOURNAL OF

ped on line

PEDIATRIC DERMATOLOGY

Cutis marmorata/Cutis marmorata telangiectatica congenita. 4

Down syndrome: cutaneous signs. 7

Diffuse cutaneous mastocytosis. 13

Facial viral warts: epidemiological data. 17

Single non healing digital ulcer. An unusual presentation of leprosy. 22

Diagnosis and treatment of persistent nephrocalcinosis due to neonatal subcutaneous fat necrosis. 26

Nasolabial cyst. 31

Prevention and treatment of hemangioma rebound after discontinuation of propranolol. 35

Neonatal hemangioma: difficulties in diagnosis. 49

Prepubertal longitudinal melanonychia. 50



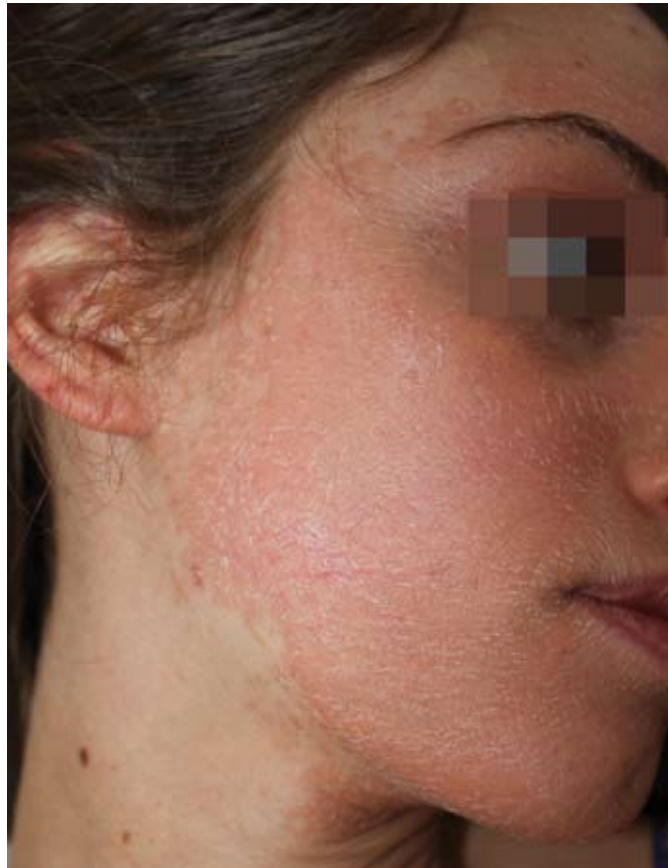

Congenital hypertrichotic hypermelanic nevus. 52

Idiopathic eruptive macular pigmentation. 53

Herpes zoster varicellosus. 54

Tinea faciei, psoriasis or atopic dermatitis? 55

Neonatal sucking blisters. 56

Generalized granuloma annulare. 57

Lichen anulatus. 58

Familial lichen sclerosus. 59

Pityriasis rubra pilaris. 60

Patch mastocytoma with silent history. 62

Skin metastases as a clue to the diagnosis of breast cancer. 63

Lymphangitic sporotrichosis. 64

POST-GRADUATE JOURNAL OF
THE EUROPEAN SOCIETY FOR
PEDIATRIC DERMATOLOGY
ISSN 2281 - 9649



vol. 24, **1** 2014