

*Congenital malalignment of the great toenail.* 5

*Facial nevus sebaceous in six children.* 9

*Childhood bullous pemphigoid.* 15

*Tuberculosis verrucosa cutis in a 17-year-old boy.* 19

*Pseudocysts or alopecic aseptic nodules of the scalp in a 10-year-old boy.* 23

*Lichen sclerosus with vulvar anatomical changes in a girl.* 26

*Genital and anal anatomical variants.* 29

*Incontinentia pigmenti in a newborn and her 33-year-old mother.* 49

*Familial aplasia cutis.* 50

*Congenital giant cerebriform melanocytic nevus.* 51

*Nevus spilus appearing at birth as multiple congenital melanocytic nevi.* 52



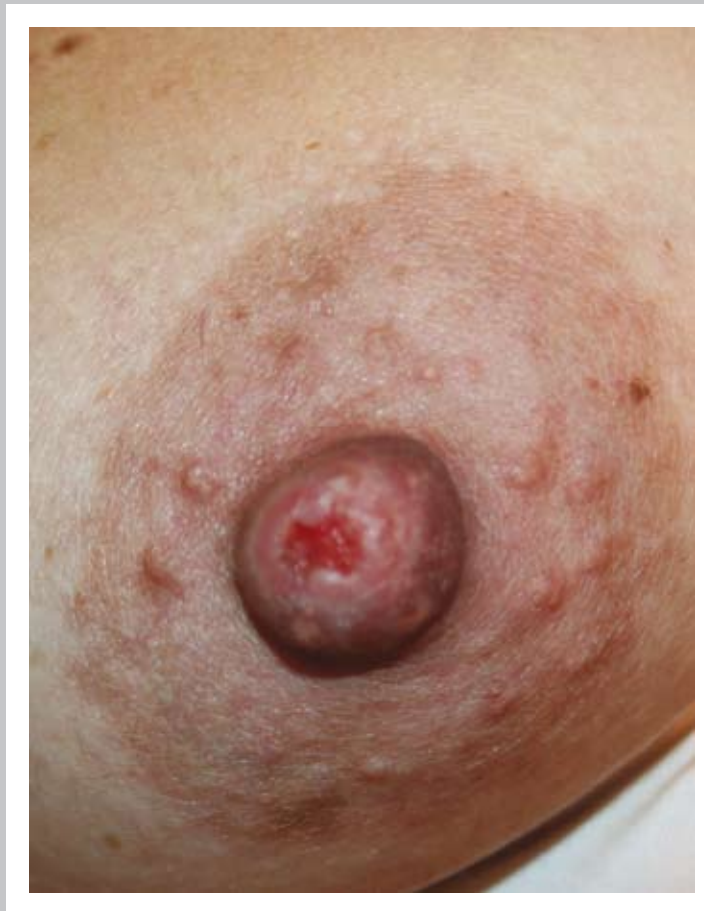

*Efficacy of topical propranolol in superficial hemangioma.* 54

*Ulceration of hemangioma during treatment with oral propranolol.* 55

*Recurrent cutaneous Herpes Simplex (HS) following neonatal HS.* 56

*Eccrine hidradenitis in a 15-month-old baby girl.* 57

*Focal vitiligo.* 58

*Lichenoid dermatitis.* 59

*Congenital melanocytic nevus regressed after superimposed psoriasis.* 60

*Erosive adenomatosis of the nipple.* 62

*Concomitant mastocytosis and juvenile xanthogranuloma.* 63

*Plexiform neurofibroma in peripheral neurofibromatosis.* 64