

*Localized congenital hypertrichosis / Hairy nevus.* 132

*Psychogenic purpura (Gardner-Diamond syndrome). Recurrent spontaneous painful ecchymosis and systemic symptoms.* 135

*Multiple familial glomangiomas with variable pathological findings.* 138

*Erythrodermic psoriasis.* 142

*Lipschutz ulcer associated with mixed EBV/CMV infection.* 145

*Childhood rosacea. Report of 11 cases.* 149

*Scalp hair whorl. Epidemiological study in 510 subjects.* 160

*Non-ossifying fibroma of bone and ipsilateral hypermelanic nevus. An example of the relationship between skeletal and pigment abnormalities.* 168



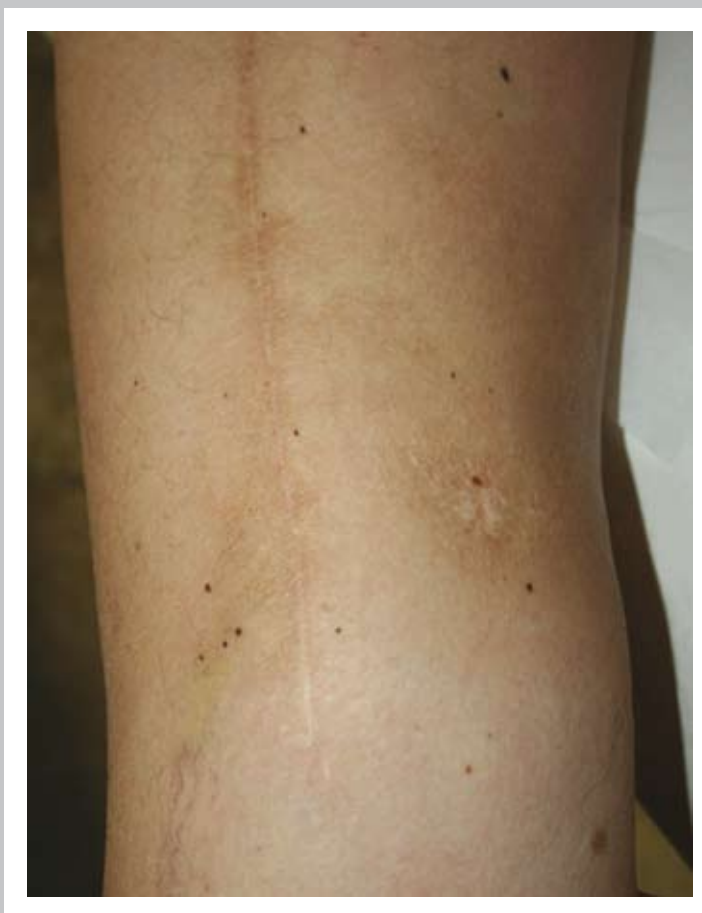

*McCune-Albright syndrome.* 178

*Localized synchronous acquired post-radiotherapy melanocytic nevi.* 179

*Woolly hair nevus followed by epidermal nevus.* 180

*Cutis marmorata telangiectatica congenita unresponsive to propranolol.* 182

*Localized discoid lupus erythematosus.* 183

*Psoriasis arising on previous pityriasis rosea.* 184

*Psoriasis with balanoprepupal lesions.* 185

*Bullous lichen planus.* 186

*Idiopathic calcinosis cutis universalis.* 188

*Papular xanthoma.* 190

*Acquired cutaneous Langerhans cell histiocytosis.* 192