

EUROPEAN JOURNAL OF

ped on line

PEDIATRIC DERMATOLOGY

*Exostosis / Fibro-
osseous pseudotumor of
the digit.* 196

*Vulvar inflammatory li-
near verrucous epidermal
nevus.* 199

*Dermatitis due to self-
aggressive behaviors in
pediatric age.* 203

*Pachyonychia congenita
associated with granulo-
sis rubra nasi.* 214

*Atlas of black pediatric
dermatology.* 219

*Age of onset of X-linked
ichthyosis.* 241

*Pigmentary mosaicism
with recurrent inflamma-
tion and hemiparesis.* 242

*Misleading at birth con-
genital melanocytic ne-
vus in a newborn with
NF1.* 244

*Hair collar sign around
hemangioma.* 245



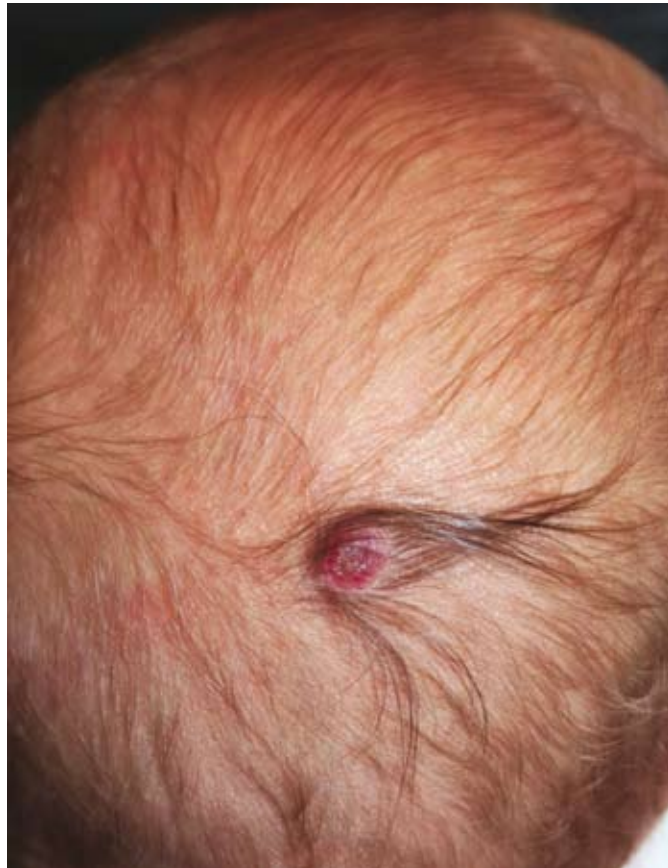

*Subungual precursor of
hemangioma.* 246

*The prolonged observa-
tion clarifies the diagnosis
of lymphangioma.* 247

*Primary warty tubercu-
losis-like infection due
to Mycobacterium avium
complex in immunocom-
petent host.* 248

*Pityriasis versicolor of
the face in an adult.* 249

*Rosacea-like cystic
acne.* 250

*Psoriasis limited to Becker
nevus of the back.* 251

*Fibro-osseous pseudotu-
mor of the digit.* 252

*Response to propranolol
as a clue to the diagnosis
of hemangioma.* 254

*Dermatitis artefacta simu-
lating trichophytic ring-
worm.* 255

Ecchymotic urticaria. 256

POST-GRADUATE JOURNAL OF
THE EUROPEAN SOCIETY FOR
PEDIATRIC DERMATOLOGY
ISSN 1122 - 7672



vol. 23, **4** 2013