

EUROPEAN JOURNAL OF

# ped on line

PEDIATRIC DERMATOLOGY

*Segmental vitiligo/Peri-pubertal hypopigmented pityriasis versicolor.* 108

*A new dermoscopic sign in juvenile xanthogranuloma.* 111

*Scurvy in a boy with thalassemia major.* 119

*Incontinentia pigmenti associated to unilateral complete cleft lip in a male newborn.* 123

*Self-healing post-injection subcutaneous atrophy.* 127

*Early cutaneous leishmaniasis in a baby.* 131

*Congenital melanocytic nevus. Clinical and dermoscopic signs of malignancy.* 135

*Median raphe cyst.* 144

*Idiopathic aquagenic palmar keratoderma.* 156

*Hemihypertrophy of the tongue.* 157



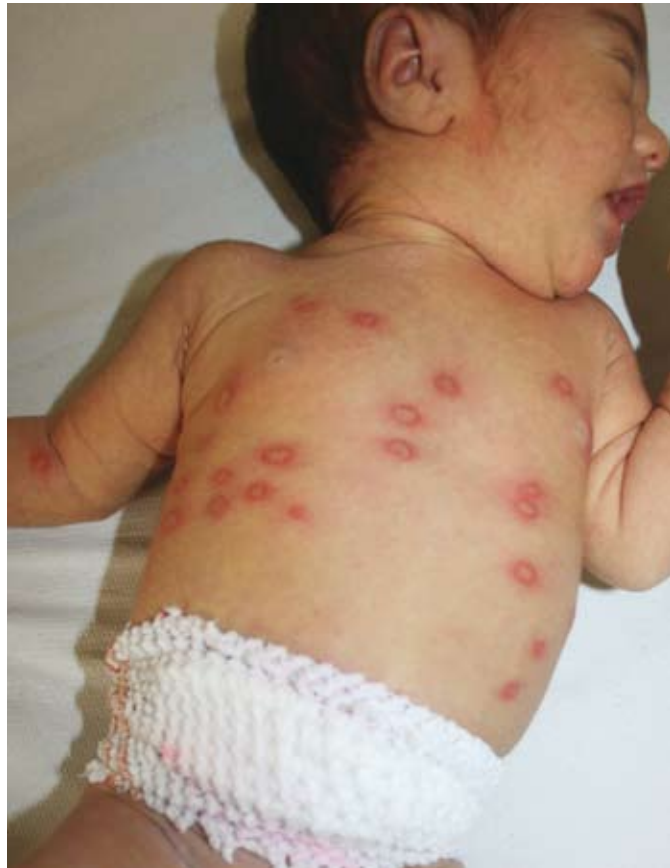

*Regression of melanocytic nevi on the lines of bending.* 158

*Congenital neurofibroma with hypertrichosis.* 159

*Neonatal Herpes Simplex.* 160

*Segmental atopic dermatitis.* 161

*Posthitis: an exceptional localization of atopic dermatitis.* 162

*“Epidemic” swimming pool dermatitis: a new disease.* 163

*Idiopathic facial aseptic granuloma of children.* 164

*Familial scleroderma.* 165

*Evaluation of efficacy of topical propranolol.* 166

*Rebound effect after topical treatment with propranolol.* 167

*Erythema “ab igni” of the back.* 168

POST-GRADUATE JOURNAL OF  
THE EUROPEAN SOCIETY FOR  
PEDIATRIC DERMATOLOGY  
ISSN 1122 - 7672



vol. 22, **2** 2012