

EUROPEAN JOURNAL OF  
**pd**  
PEDIATRIC DERMATOLOGY

*Lichen ruber planus/Lichen aureus.* 196

*Segmental eczema.* 199

*Meyerson's nevus and Meyerson's phenomenon.* 204

*Lichen planus following the lines of Blaschko.* 210

*Superficial migratory thrombophlebitis.* 213

*Self-healing Langerhans cell histiocytosis.* 217

*Ichthyosis bullosa of Siemens. Case report.* 221

*Pigmented purpuric dermatoses.* 225

*Watson syndrome due to fresh mutation.* 241

*Schnitzler's syndrome with IgA-IgG paraproteinemia and acquired cutis laxa.* 242

*Congenital melanocytic nevus with surgical scar.* 243



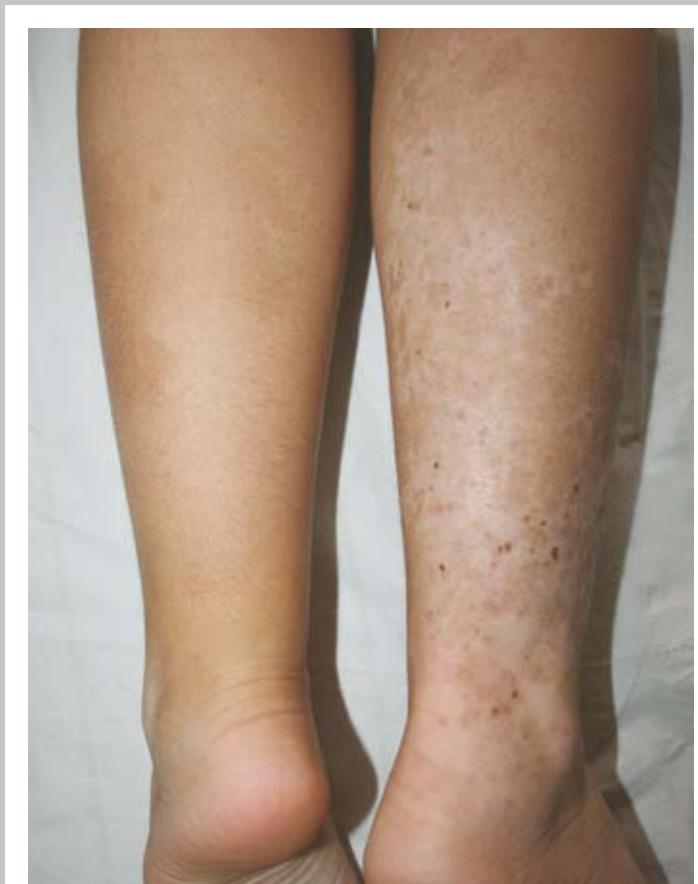

*Molluscum contagiosum superimposed on congenital melanocytic nevus.* 244

*Late onset nevus spilus.* 245

*Urachal fibrous band unveiled by a red umbilical papule.* 246

*Phakomatosis pigmento-vascularis.* 248

*Tinea capitidis due to Trichophyton rubrum.* 249

*Discoid subacute LE and anorexia.* 250

*Verrucous carcinoma in recessive dystrophic epidermolysis bullosa.* 251

*Paraneoplastic multiple familial pilomatricomas.* 252

*Acquired melanocytic nevi due to topical immunosuppression.* 254

*Monolateral cystic acne on residua of hemangioma.* 256

POST-GRADUATE JOURNAL OF  
THE EUROPEAN SOCIETY FOR  
PEDIATRIC DERMATOLOGY  
ISSN 1122 - 7672



vol. 21, 4 2011