

EUROPEAN JOURNAL OF

pd

PEDIATRIC DERMATOLOGY

Sped. in a.p. 45% - art. 2, co. 20/B, L. 662/96, FI. Bari - Taxe parçue - Tassa riscossa - Italy

Epidermal nevus of the vulva/Genital warts. 4

DRESS in a girl due to lamotrigine. 7

Lipoatrophy due to insulin analogues. 11

Familial eruptive vellus hair cysts. 16

Volkmann ischemic contracture. 19

Giant smooth muscle hamartoma. 22

Acquired blaschkitis. 25

Hyperpigmented nevus. 29

Brain hemangioma. 49

Atopic dermatitis on nuchal salmon patch. 50

Halo nevus. 51

Nodular eruption due to A(H1N1)v. 52

Onychomycosis due to Candida rugosa. 53

Phthirius pubis adjacent to macula cerulea. 54

ACD after henna tattoo. 55

Neonatal alopecia areata. 56

Hypotrichotic nevus. 57

Actinic lichen planus in an 11-year-old boy. 58

Localized juvenile pityriasis rubra pilaris. 59

Alterations of Bruch's membrane in pseudo-xanthoma elasticum. 60

Monostotic eosinophilic granuloma. 61

Acquired acrodermatitis enteropathica-like s. 62

Notalgia paresthetica. 63

Extracutaneous hemangiomas. 64



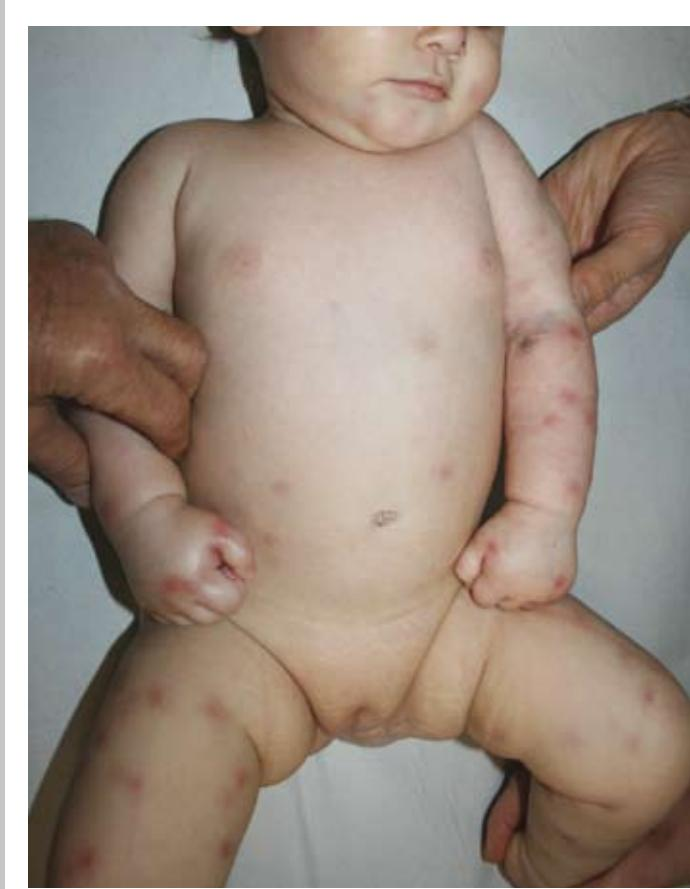

POST-GRADUATE JOURNAL OF
THE EUROPEAN SOCIETY FOR
PEDIATRIC DERMATOLOGY
ISSN 1122 - 7672



1
vol. 21, 2011