

Hypopigmented pityriasis versicolor. 92

Kissing hypermelanic nevus. 95

Lichen planus-like pityriasis rosea. 99

Treatment of lichen nitidus with topical corticosteroid. 103

*A case of acrogeria.*107

Childhood rosacea. 111

Unilaterally clustered facial melanocytic nevi in dizygotic twins. 115

Pigmented lesions in Goltz syndrome. 120

Nevus of Ota with Turner syndrome. 123

Terra firma-forme dermatosis. 138



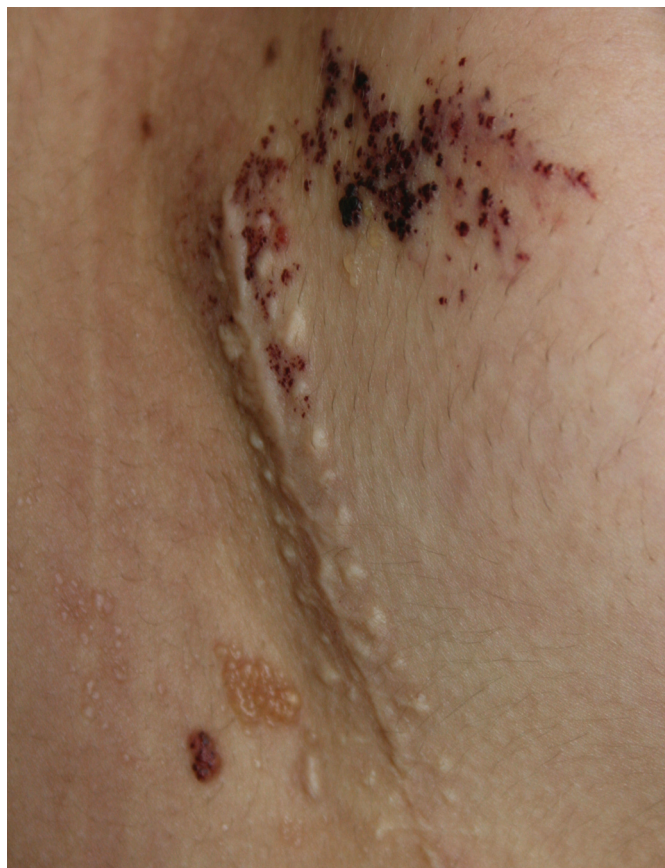

*Plantar hemangioma.*140

Tinea cruris in lamellar ichthyosis. 142

Muscle hemangioma. 143

External angular dermoid. 144

Epidermal nevus. 145

Reed nevus. 146

Pseudomelanoma on hypertrophic scar. 147

Bullous aplasia cutis. 148

*Neonatal leishmaniasis.*149

Self-healing skin myeloid leukemia. 150

Indeterminate cell histiocytosis. 151

Recurrent lymphangioma. 152

TAXE PARÇUE - TASSA RISCOSSA - ITALY