

*Nevi with hypertrichosis.* 220

*Congenital melanocytic nevus of the oral mucosa.* 223

*A scholastic outbreak of tinea due to T. soudanense.* 227

*Pityriasis lichenoides-like mycosis fungoides.* 231

*Hypomelanosis of Ito with ventricular septal defect.* 235

*Juvenile xanthogranuloma.* 239

*Phakomatosis pigmentovascularis type IIb.* 243

*Topical propranolol in the superficial infantile hemangioma.* 247

*Langerhans cell/indeterminate cell histiocytoma.* 262

*Onychomadesis and hand-foot-mouth disease.* 268

*Cephalhematoma.* 269



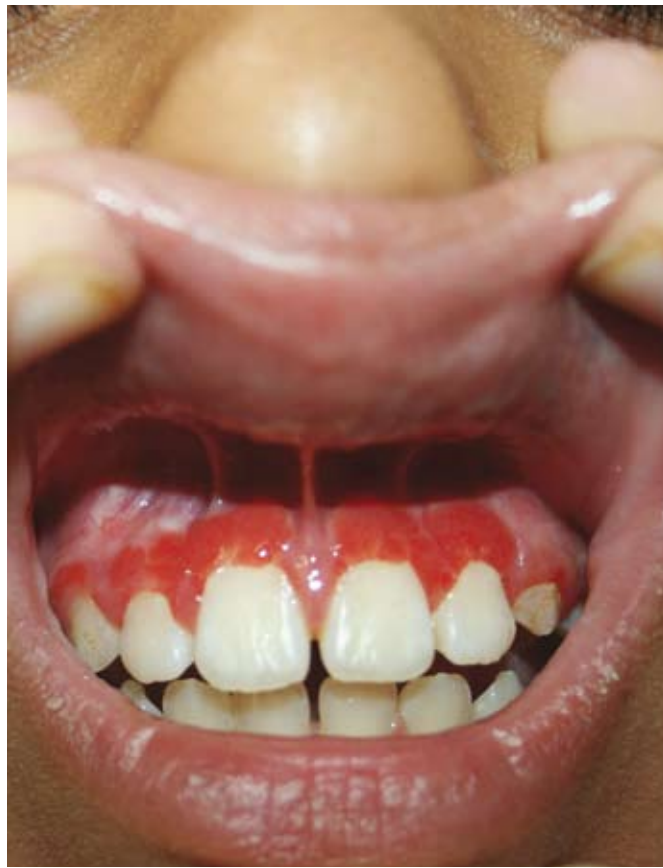

*Juvenile xanthogranuloma and peripheral neurofibromatosis.* 270

*Neonatal ulcer in the diaper area as an expression of hemangioma.* 271

*Congenital hemangioma and smooth muscle hamartoma.* 272

*Triangular alopecia.* 273

*Initial scabies.* 274

*Eosinophilic folliculitis.* 275

*Segmental vitiligo with inflammatory border.* 276

*Discoid lupus erythematosus.* 277

*Plasma cell gingivitis.* 278

*Deep juvenile xanthogranuloma.* 279

*Lichen striatus with involvement of the nail matrix.* 280