

*Role of antimicrobial peptides and cathelicidins in atopic dermatitis.* 132

*Sebaceous nevus.* 142

*Vulvar mastocytosis.* 146

*Mucocutaneous cysts in the newborn.* 150

*Diffuse hyperpigmentation in children.* 154

*H syndrome with Arnold-Chiari malformation.* 158

*Griscelli syndrome: a rare cause of hair and skin hypopigmentation.* 162

*Confluent and reticulated papillomatosis associated with PFAPA syndrome.* 166



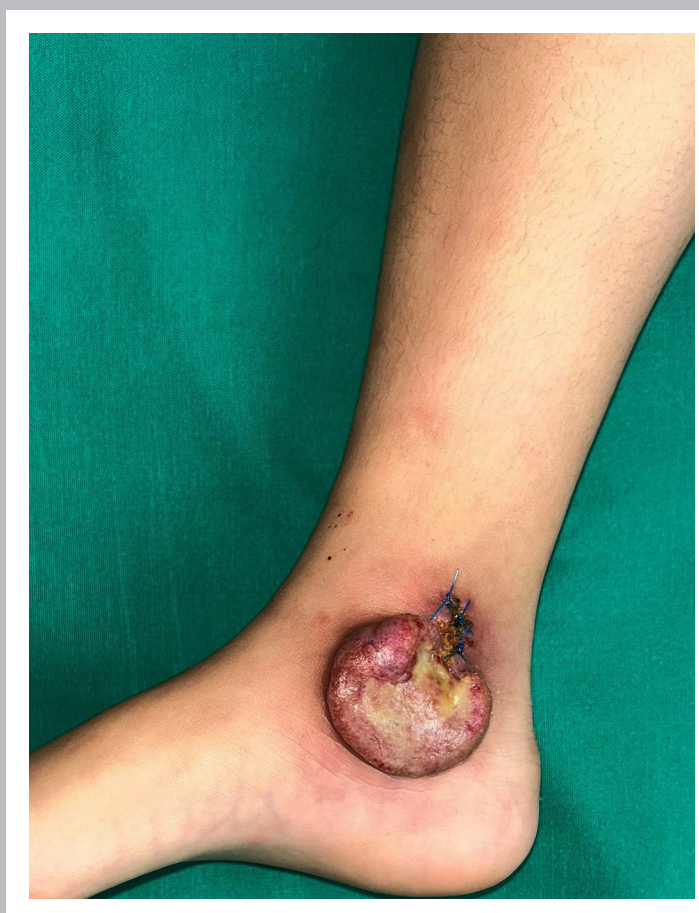

*Ecthyma gangrenosum in a child.* 169

*Carvajal syndrome in children.* 173

*Lichen planopilaris in children.* 177

*Metastatic spitzoid melanoma in a 6-year-old girl.* 181

*Omphalomesenteric duct remnant in a child with neurofibromatosis type 1.* 184

*Schamberg purpura in a girl.* 186

*Lichen spinulosus in a patient with Wilson's disease.* 188

*Urticaria-angioedema complicated by intussusception.* 190