

*Importance of pediatric dermatologists for early diagnosis of Fabry disease.* 4

*Congenital agminated Spitz nevus.* 10

*BCGitis in a child with common variable immunodeficiency.* 14

*Lichen planopilaris and alopecia areata.* 19

*Neurofibromatosis type 1 and piebaldism.* 23

*Pigmented epithelioid melanocytoma.* 27

*Multisystem Langerhans cell histiocytosis.* 30

*Efficacy of oral losartan in recessive dystrophic epidermolysis bullosa.* 34

*Tuberous sclerosis complex: a family case.* 38

*Necrotising cellulitis in*



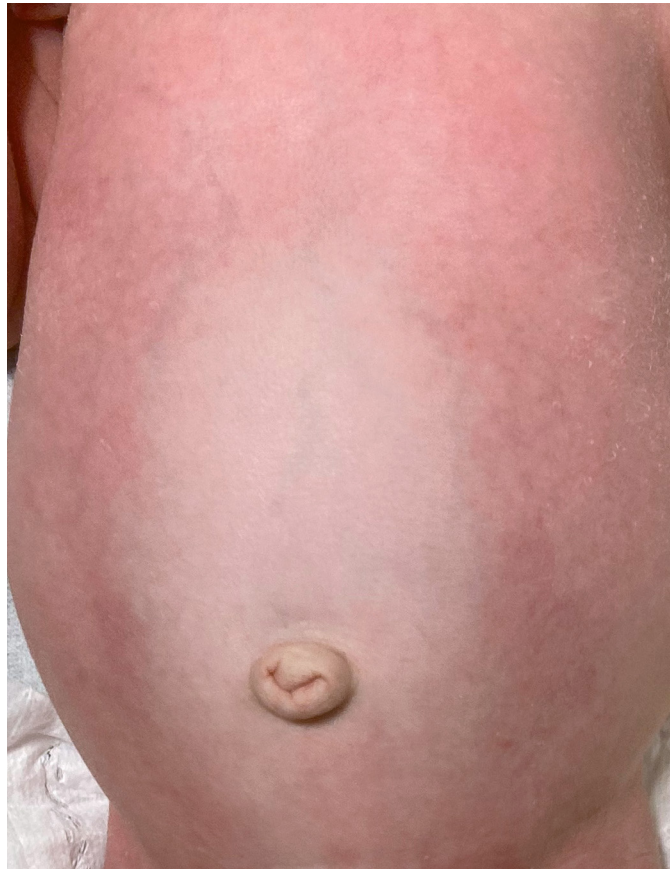

*an ex preterm neonate with group B streptococcal sepsis.* 43

*Localized congenital erosive vesicular dermatosis healing with elastic reticulated scars.* 46

*Use of 365 nm fluorescence dermoscopy for diagnosis of pityriasis versicolor.* 49

*Neonatal kerion celsi superimposed on atopic dermatitis.* 52

*Thoracic faun tail associated with spinal dysraphism.* 55

*Facial purpuric cellulitis after ear piercing.* 58

*Norwegian scabies in a 4-month-old child after topical corticosteroid therapy.* 60

*An unusual side effect of topical corticosteroids.* 62