

EUROPEAN JOURNAL OF

# ped on line

PEDIATRIC DERMATOLOGY

*The importance of determining the severity of ichthyosis.* 132

*Clinical and pathogenetic insights into herpes zoster duplex.* 137

*Congenital vitiligo.* 142

*Kwashiorkor caused by a vegan diet.* 146

*Focal dermal hypoplasia: a case with severe chest abdominal wall defect.* 149

*Digital gangrene in an adolescent with psoriasis.* 153

*Severe Cytomegalovirus pneumonia in a child with ectodermal dysplasia.* 157



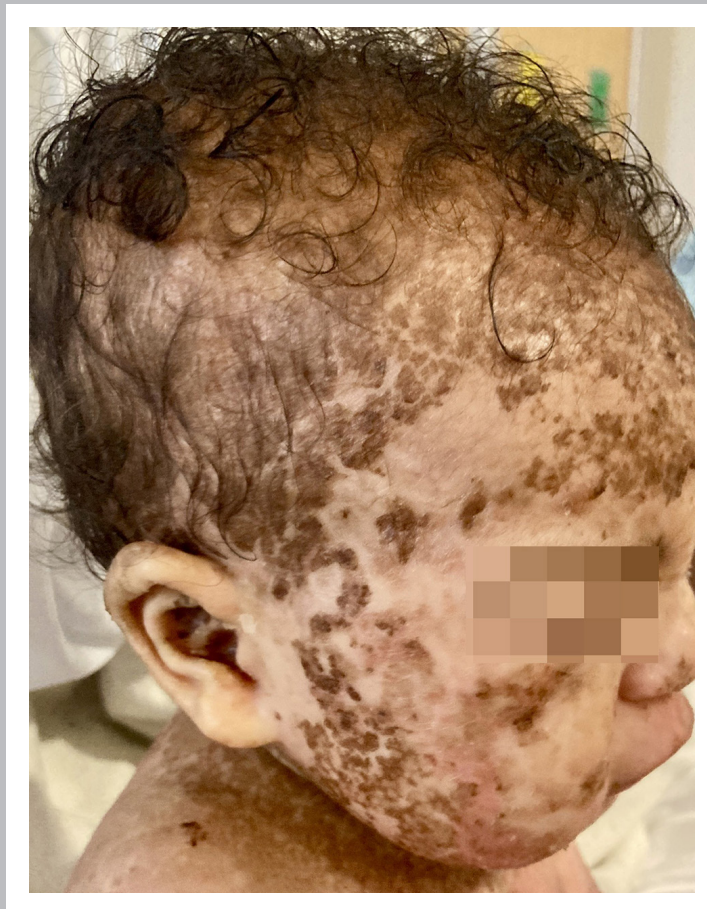

*White hair casts in traction alopecia.* 160

*KLICK syndrome.* 164

*Nevus lipomatous cutaneous superficialis.* 167

*Primary cutaneous Langerhans cell histiocytosis followed by systemic involvement.* 171

*Idiopathic facial aseptic granuloma.* 174

*Atypical presentation of an epidermal nevus.* 177

*Congenital subcutaneous myofibroma.* 181

*Recurrent Herpes simplex of the finger.* 188

*Infantile acne.* 190

POST-GRADUATE JOURNAL OF  
THE EUROPEAN SOCIETY FOR  
PEDIATRIC DERMATOLOGY  
ISSN 2281 - 9649



European  
Society for  
Pediatric  
Dermatology

vol. 34,

3

2024