

*The effect of early systemic propranolol treatment on color improvement of infantile hemangioma.* 4

*Dermal melanocytosis as a sign of GM1 gangliosidosis.* 12

*Pyogenic granuloma-like de novo melanoma in a 3-year-old little girl.* 16

*Hematohidrosis.* 20

*Lethal prematurity ichthyosis syndrome.* 25

*Erythema migrans with secondary lymphangitis.* 29

*Molluscum contagiosum in a 7-year-old little girl with HIV infection.* 33



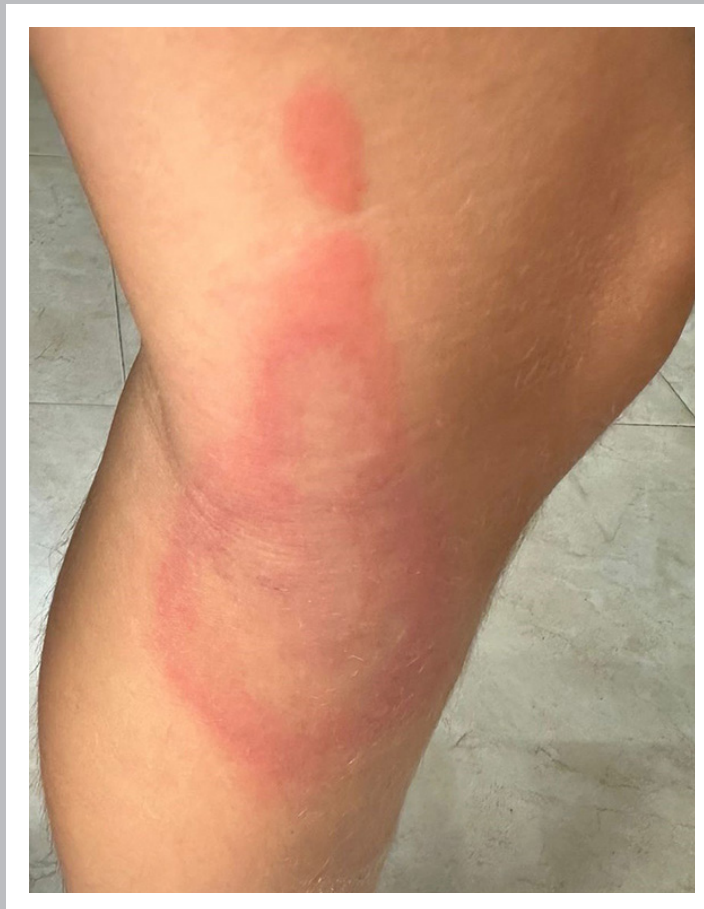

*Black hairy tongue caused by linezolid.* 38

*Linear porokeratosis in a 13-year-old girl.* 41

*Alopecia areata incognita.* 44

*Terra firma-forme dermatosis.* 48

*Adalimumab induced alopecia areata in a patient with arthritis.* 51

*Position Paper on the use of sunscreens.* 54

*Unilateral ciliary and superciliary madarosis.* 58

*Efficacy of secukinumab in an adolescent with generalized pustular psoriasis.* 61

*Tinea faciei mimicking NLE* 63