

*Hair shaft, an overview for pediatric pathologists.* 196

*Osteoma cutis as a diagnostic sign of Albright hereditary osteodystrophy.* 209

*White epidermal nevus: a new early cutaneous sign of tuberous sclerosis complex.* 213

*Acral skin peeling syndrome.* 218

*Topical beta-blocker therapy and pyogenic granuloma.* 222

*Berardinelli-Seip congenital lipodystrophy in a 5-year-old girl.* 228

*Progressive symmetric erythrokeratoderma with absent mutation in LOR gene.* 232



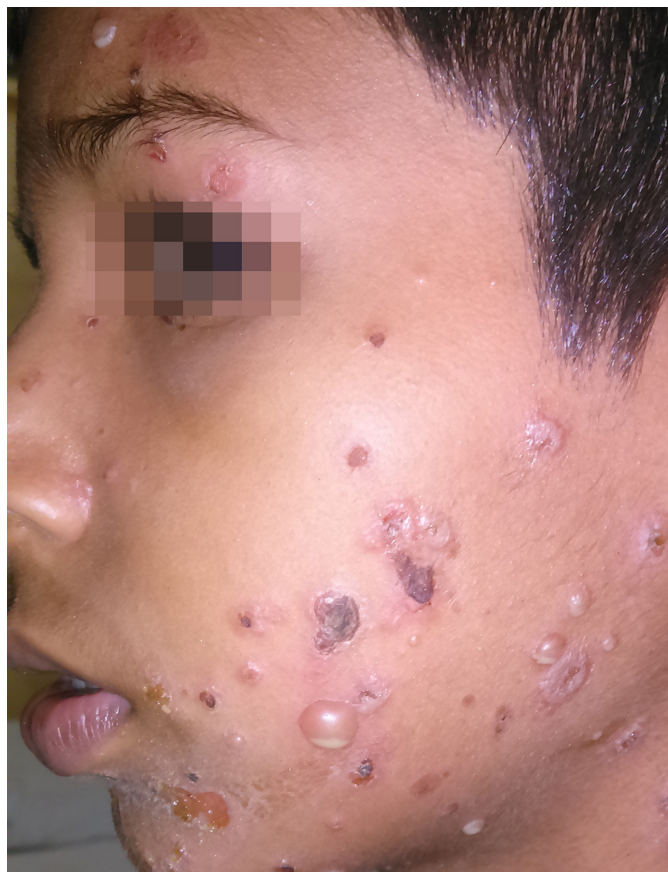

*Metopic ridge and trigonocephaly.* 235

*Toxic epidermal necrolysis as presenting manifestation of cutaneous lupus erythematosus.* 238

*Primary cutaneous anaplastic large cell lymphoma T/ALK-.* 241

*Acquired epidermodysplasia verruciformis in a child with HIV infection.* 245

*Riga-Fede disease.* 249

*Trichotillomania with regrowth of curly hair in the area treated with minoxidil.* 252

*Bullous impetigo with hypopyon.* 256