

*Dynamic observation of the formation of melanocytic spheroids induced by repeated long-term trypsinization.* 2

*Clinical aspects and SCORMA index assessment in cutaneous mastocytosis in 36 pediatric patients.* 11

*Sporotrichosis in children.* 18

*Biologics in pediatric psoriasis.* 27

*Angiolupoid sarcoidosis with systemic involvement in an 11-year-old girl.* 32

*Aquagenic palmoplantar keratoderma and cystic fibrosis.* 36

*Junctional EB without pyloric atresia due to*



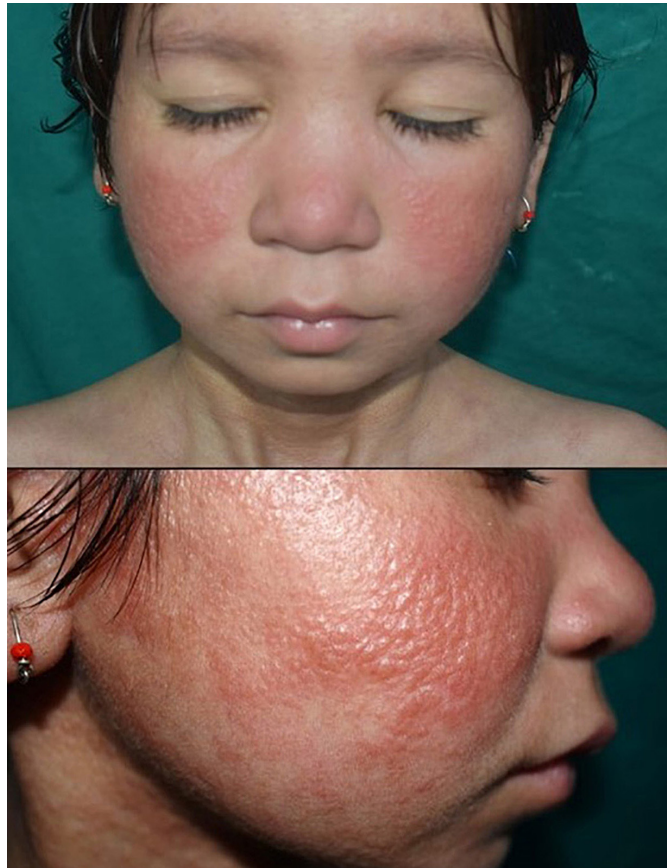

*ITGB4 mutation.* 40

*Congenital linear ulcerative and scarring lesions associated with fetus papyraceus. Unilateral aplasia cutis congenita type V?* 45

*Mastocytosis in plaques with secondary pachyderma.* 48

*Acute hemorrhagic edema of infancy.* 52

*Axillary accessory breasts in a girl.* 55

*Blaschko-linear lichen striatus type eruption followed by colocalized segmental vitiligo.* 58

*Non-febrile generalized pustular psoriasis of childhood followed by plaque psoriasis of the face.* 62