

*Research progress on the induction of melanocytes in vitro.* 196

*Dermoscopy as a useful tool for short term monitoring of infantile hemangioma after oral propranolol onset.* 204

*Hydroa vacciniforme-like lymphoproliferative disorder.* 209

*Woolly hair in twins.* 215

*Bullous erythema multiforme post Corbevax vaccine.* 218

*Phototoxic eruption secondary to doxycycline treatment for MEK inhibitor-induced acneiform dermatitis.* 222

*Herpes zoster in a 10-month-old girl.* 227



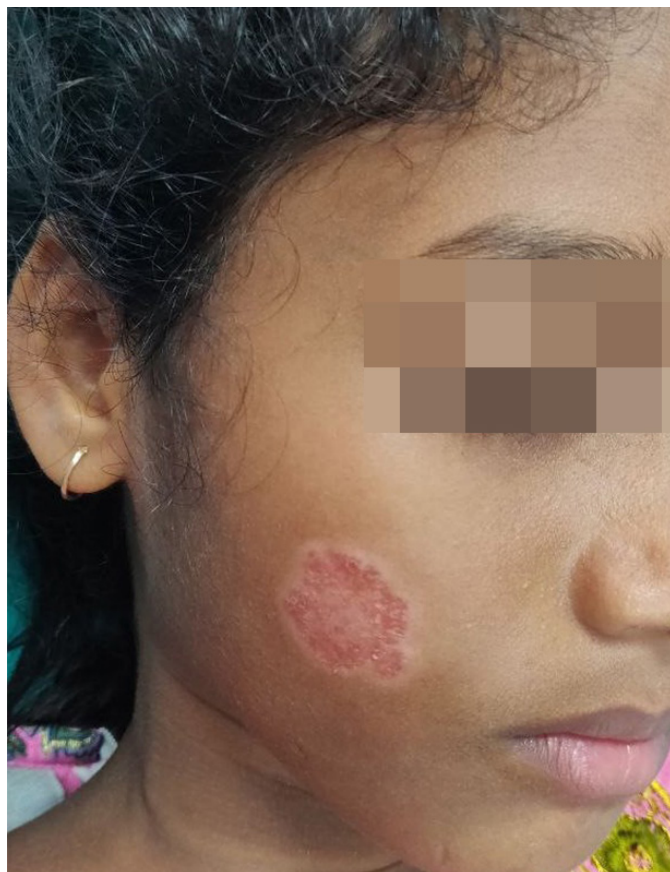

*Atrophic dermatofibrosarcoma protuberans. A pediatric case.* 230

*Incontinentia pigmenti with exudative and pigmented lesions in the neonatal period.* 233

*Lupus vulgaris in an 11-year-old girl.* 236

*Verrucous venous malformation (formerly verrucous hemangioma): a difficult to classify vascular lesion.* 239

*Cydnidae (burrowing bug) pigmentation in a 6-month-old baby.* 242

*Rabson-Mendenhall syndrome in a 6-year-old girl.* 245

*Inverse psoriasis followed by lichen sclerosus.* 248

*Acneiform nevus.* 251