

*Congenital smooth muscle hamartoma/Post-vaccination hypertrichotic granuloma.* 4

*Pediatric pyoderma gangrenosum associated with Crohn's disease.* 6

*Eruptive xanthomas with thousands of lesions.* 12

*Multiple familial trichoepithelioma.* 16

*Pediatric vulvar lichen sclerosus.* 20

*Recurrence of chilblain-like lesions in children during the second COVID-19 wave.* 25

*On the classification of phacomatosis pigmentovascularis.* 28

*PUVA therapy and progressive symmetric erythrokeratoderma.* 33

*Segmental Darier disease.* 36



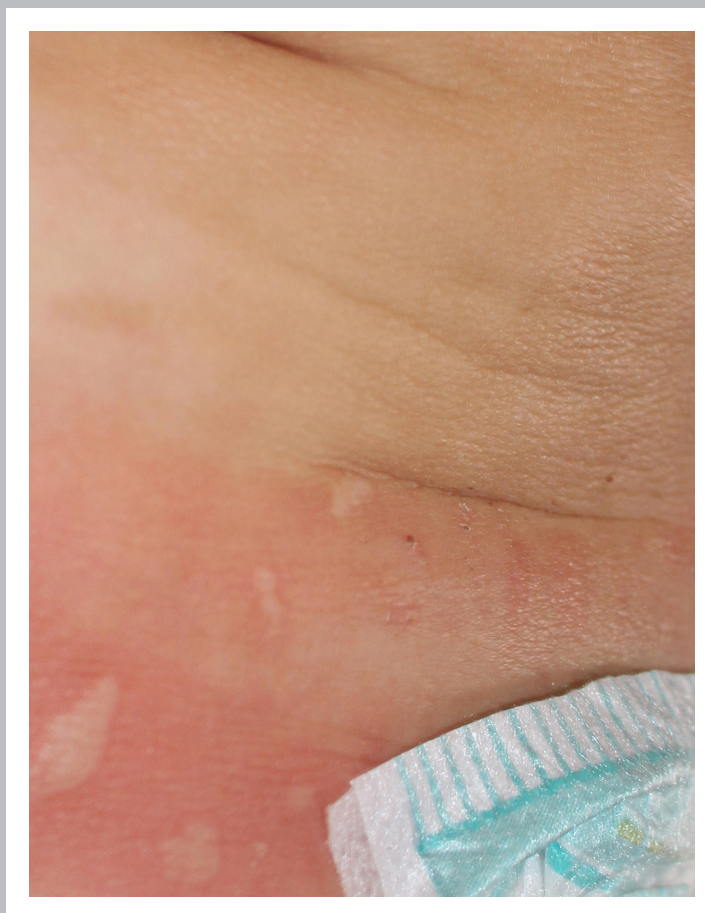

*Meyerson phenomenon around mastocytoma.* 39

*Hypertrichotic granuloma at vaccination site.* 41

*Idiopathic facial aseptic granuloma treated with doxycycline.* 44

*Non-bullous recurrence of bullous lichen planus.* 46

*Non-bullous diffuse cutaneous mastocytosis.* 49

*Papular mastocytosis with small monomorphic lesions.* 53

*Localized type A lymphomatoid papulosis.* 56

*Multiple pilomatrixomas.* 59

*Acquired perioral cutaneous Langerhans cell histiocytosis.* 62