EUROPEAN JOURNAL OF



Smooth muscle hamartoma/Mastocytoma. 132

Common salt vs clobetasol propionate in the treatment of umbilical granuloma. 134

Fatalstaphylococcalscaldedskinsyndromein a newborn.137

Childhood leprosy. 142

Congenital smooth muscle hamartoma. 147

Edematous cutaneous loxoscelism associated with airway obstruction. 151

Pseudoxanthoma elasticum presenting in teenage sisters. 155

Bilateral congenital triangular alopecia in two children. 161

Supraumbilical midline raphe and infantile hemangioma. 166

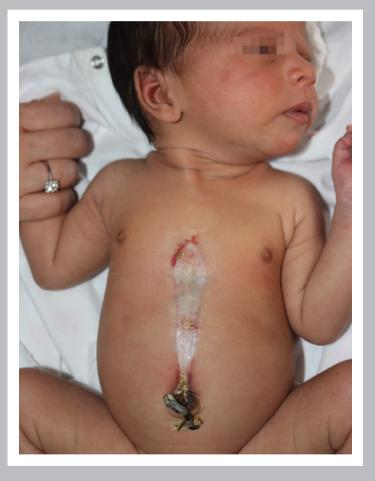

Peripubertal acneiform nevus. 169

Bullous urticaria in a 2-month-old girl with COVID-19. 172

Lichen scrofulosorum in an 18-year-old patient. 175

Erythrodermic tinea corporis with iatrogenic Cushing. 178

Crohn's disease in a young psoriatic patient previously exposed to ixekizumab. 181

Peripubertal nevoid telangiectasias. 184

Dermatofibrosarcoma protuberans. 187

Lymphomatoid papulosis in a 2-year-old child. 190

POST-GRADUATE JOURNAL OF THE EUROPEAN SOCIETY FOR PEDIATRIC DERMATOLOGY ISSN 2281 - 9649



