

*Herpes simplex vs  
Aphthae.* 68

*Multi-center clinical  
characterization of pa-  
tients with pediatric vi-  
tiligo.* 70

*Orofacial granuloma-  
tosis in a boy.* 77

*Ecthyma gangrenosum  
after circumcision.* 81

*A newborn with acute  
generalized exanthe-  
matous pustulosis.* 87

*The value of eosinophi-  
lic cationic protein in  
atopic dermatitis.* 91

*A term newborn with  
microphthalmia, en-  
cephalocele and linear  
skin defect.* 95

*Olmsted syndrome with  
microtia.* 99



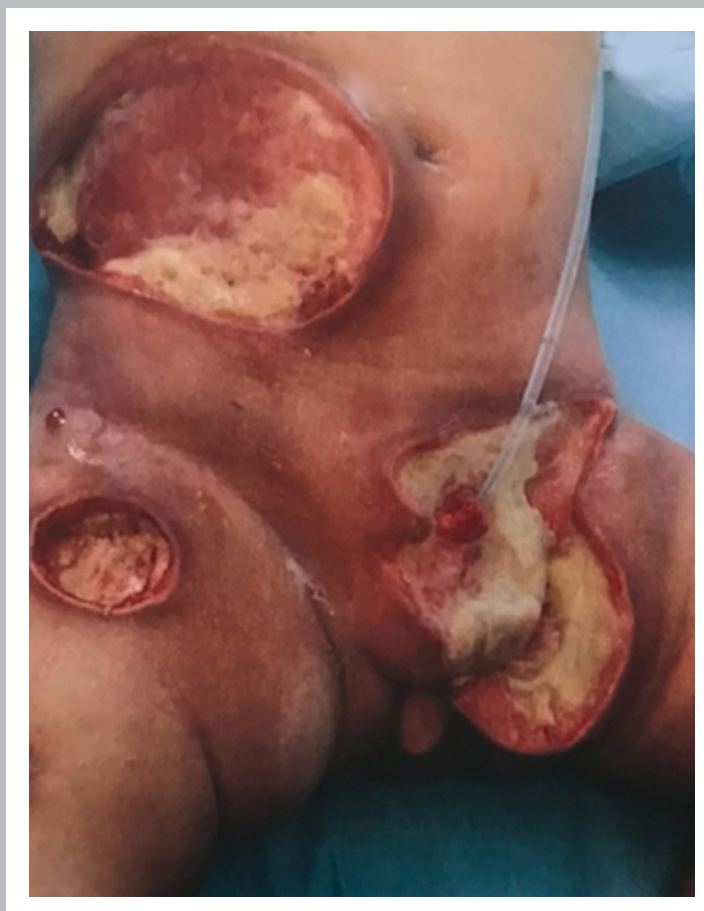

*Incontinentia pigmen-  
ti: a case with an unu-  
sual succession of evo-  
lutionary stages.* 109

*Segmental, partially  
involuting congenital  
haemangioma.* 111

*'Steeple sign' in PHA-  
CE syndrome.* 113

*Blue nevus of the hard  
palate.* 115

*SARS-CoV-2-induced  
chilblains and livedo  
reticularis.* 118

*Phthirus pubis on ma-  
cula cerulea.* 121

*Idiopathic localized in-  
volitional lipoatrophy  
in children.* 124

*Lobular capillary he-  
mangioma in a 3 month  
old baby: early or con-  
genital?* 127