

*Linear psoriasis/Lichen striatus.* 6

*A late onset cutaneous rash associated with COVID-19.* 8

*Coexistence of atopic dermatitis and skin picking disorder.* 12

*Epidermal cysts of the head and neck.* 16

*A case of griseofulvin-induced generalized erythema dyschromicum perstans.* 20

*Nail lichen planus in children.* 24

*Hand deformities in a young male patient.* 29

*The many faces of neonatal HSV infection.* 33



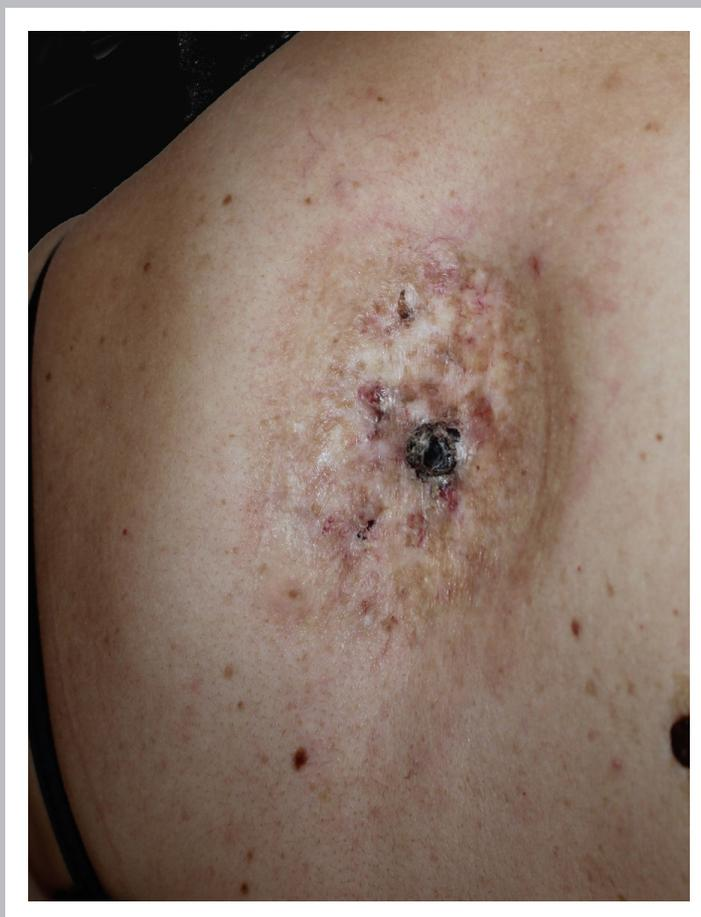

*Atypical vascular proliferation in chronic radiodermatitis secondary to radiotherapy for infantile hemangioma.* 44

*A case of unilateral nevroid hyperkeratosis of the nipple and areola.* 47

*Idiopathic chilblains and COVID toes.* 50

*Follicular mucinosis in an 11-year-old boy.* 53

*Lupus erythematosus panniculitis in a 16-year old girl.* 56

*Skin-focused repetitive behavioral disorder.* 59

*Type B lymphomatoid papulosis in a 12-year-old child.* 62