

*Differential diagnosis: pityriasis lichenoides/Lymphomatoid papulosis.* 4

*Anetoderma in a child with systemic lupus erythematosus.* 6

*Expression of several common melanocyte-associated antigens in human epidermal melanocytes in vitro.* 10

*Congenital flat vascular anomalies: differential diagnosis.* 17

*Allergic contact dermatitis in children: "emerging allergens".* 31

*Zinc deficiency during exclusive breastfeeding.* 50

*Midline anterior neck inclusion cyst.* 51

*Infantile hemangioma and pyogenic granuloma in a 12-month-old little girl.* 52



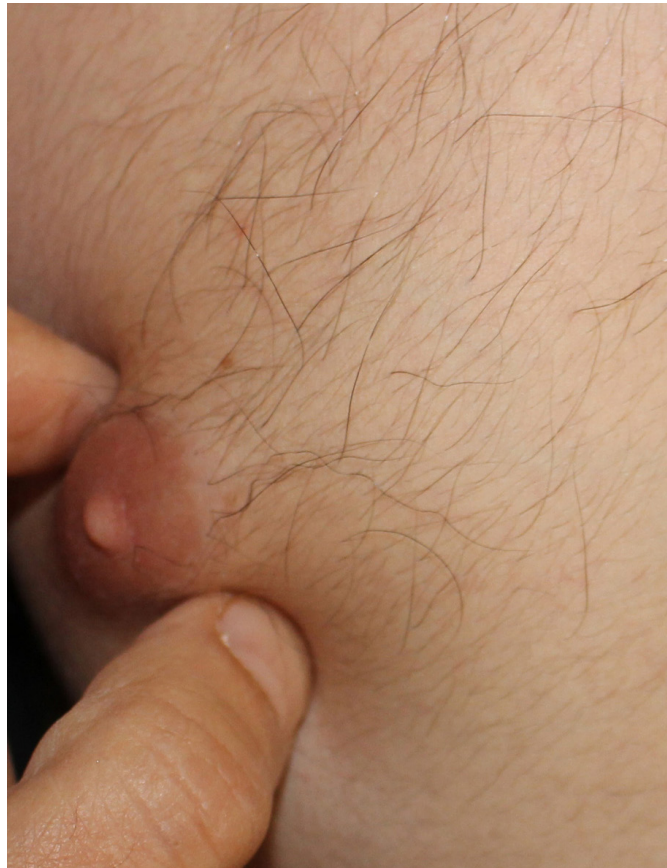

*Capillary malformation/arteriovenous malformation syndrome in a 6 year old child.* 54

*Congenital nevus spilus and sun exposure.* 55

*Frontal tinea corporis followed by tinea capitis.* 56

*Dermatitis herpetiformis: a new case after 10 years.* 57

*Segmental vitiligo or frictional Koebner?* 58

*Isotretinoin-induced gynecomastia.* 59

*Post-inflammatory dimples of the face.* 60

*Cellular benign fibrous histiocytoma in an 11-month-old child.* 62

*Mycosis fungoides in a 12-year-old boy.* 63

*Post-operative pressure alopecia.* 64