

*Lymphomatoid papulosis/Other primary cutaneous lymphomas.* 196

*Stevens-Johnson syndrome and toxic epidermal necrolysis: children and adults in comparison.* 198

*Keloid scars of the earlobe in a young black African.* 206

*Severe nummular eczema in childhood.* 209

*Epidermodysplasia verruciformis associated with sensorineural hearing loss.* 215

*Lymphomatoid papulosis.* 220

*Segmental elastic nevus with ipsilateral focal dermal hypoplasia.* 240

*Congenital acneiform nevus with vellus hair hypertrichosis.* 241

*Congenital circumscribed lymphangioma of the vulva.* 242



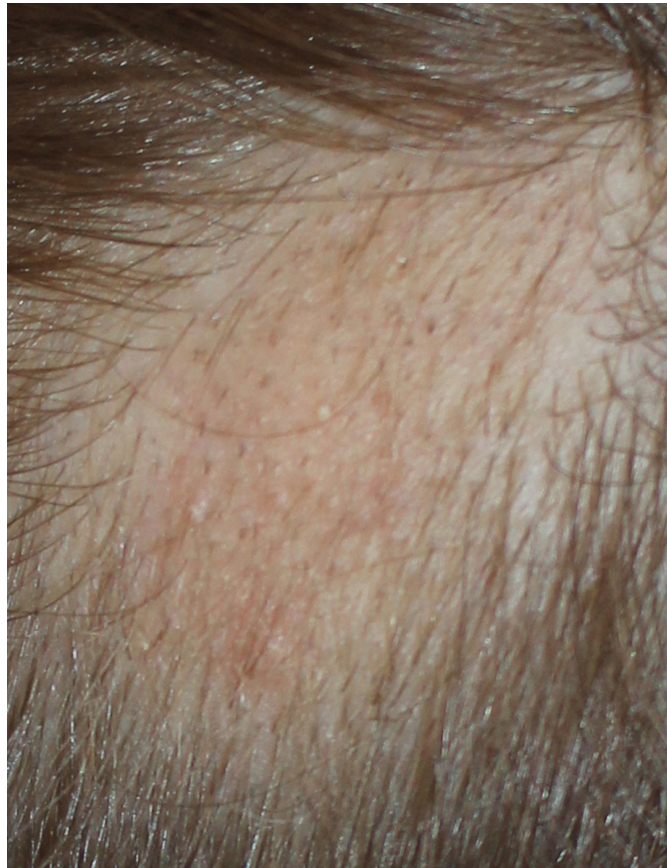

*Congenital smooth muscle hamartoma: visibility of the contraction.* 243

*Focal congenital lipodystrophy.* 244

*Melanocytic nevi and tattooing.* 246

*Gianotti-Crosti syndrome with palmo-plantar bullous lesions.* 247

*Contemporary onset of pityriasis versicolor and pityriasis rosea.* 248

*Paracetamol-induced fixed erythema.* 249

*Juvenile chondrodermatitis nodularis helices.* 250

*Bilateral lichen striatus and possible tuberous sclerosis complex.* 252

*Atopic dermatitis-like superficial morphea.* 254

*Trichoptomania.* 255

*Pseudo-Koebner in warts on tattoo.* 256