

*Graphite tattoo / Blue nevus.* 132

*Acute hemorrhagic edema of infancy.* 134

*Multiple juvenile elastoma without bone involvement.* 139

*Vitamin D3 reduced Staphylococcus aureus colonization in AD.* 143

*What's new in pediatric dermatology.* 150

*Waardenburg-like somatic mosaicism.* 174

*Congenital localized lipomatrophy and vascular malformation.* 175

*Closed nasal dermoid sinus.* 176

*Hypermelanic and hypomelanic nevus.* 178

*Longitudinal melanonychia in a child.* 179

*Nevus heterochromia of the scalp hair in two brothers.* 180



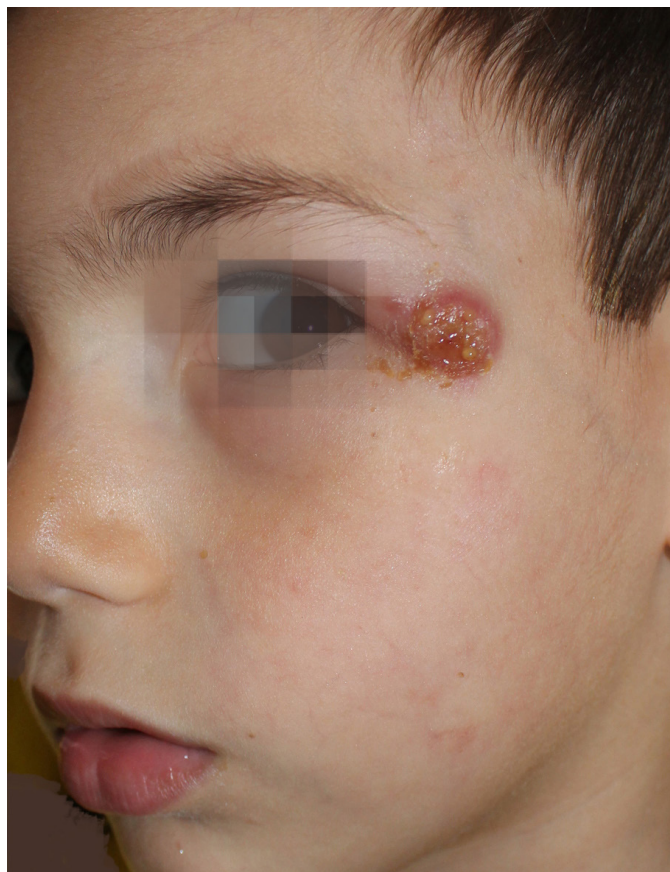

*Perilesional targetoid hemorrhage in superficial lymphangioma.* 181

*Microsporic kerion followed by dermatophytide and then by Koebnerpsoriasis.* 182

*Post-kerion sterile folliculitis.* 184

*B-type pigmentary demarcation lines in a pregnant white woman.* 185

*Pregnancy-associated melanonychia striata.* 186

*Viral acute pancreatitis-induced erythema multiforme.* 187

*Erythema annulare centrifugum: hypersensitivity reaction to Ascaris lumbricoides?* 188

*Exercise-induced petechiae of the face.* 189

*Lymphomatoid papulosis type A.* 190

*Sketched hairs in eyebrow trichotillomania.* 192