

*Molluscum contagiosum/Juvenile xanthogranuloma.* 68

*Parkes Weber syndrome. Case report.* 70

*Sjögren-Larsson syndrome in Iran.* 74

*Elastosis perforans serpiginosa.* 80

*Skin infections in children in northern Abidjan - Ivory Coast.* 83

*Fatal laryngeal papillomatosis in an infant.* 89

*Clinical manifestations of Herpes simplex in children.* 92

*Irritant reactions: a friendly aid in treating warts in children.* 103

*Precursor of hemangioma.* 111

*Tattoo and melanocytic nevi.* 112

*Self-healing Reed nevus.* 113



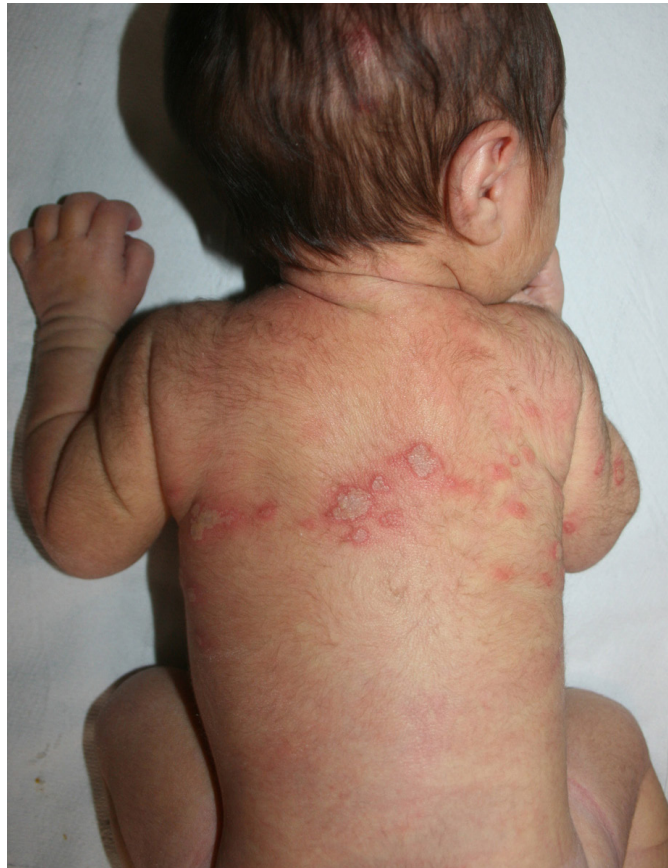

*Port-wine stain present at birth in the child, acquired in the father.* 114

*Acquired melanocytic nevus eclipse.* 116

*Verrucous lymphangioma circumscriptum.* 117

*Hypertrophic varicella scars of the scalp.* 118

*Mycoplasma pneumoniae-induced erythema multiforme.* 119

*Unilateral pityriasis rosea on the same site of previous eccrine hidradenitis.* 120

*Transient inflammatory tick bite alopecia.* 122

*Granuloma annulare and alopecia areata in a 4-year-old little girl.* 123

*Necrotizing granulomatous folliculitis of the nose.* 124

*Normolipemic xanthelasma in children.* 126

*Early cutaneous Langerhans cell histiocytosis.* 128