EUROPEAN JOURNAL OF



PEDIATRIC DERMATOLOGY

CM/AVM syndrome vs Port-wine stain. 196

Dermoscopy in suspected scabies. 198

New dermoscopy sign in hidden epidermal cyst. 205

Hypopigmentation due to Tegaderm®. 208

Dermoscopy of juvenile xanthogranuloma. 211

Summer recurrent papular dermatitis. 214

Observational clinical study of a new emollient in 26 patients with atopic dermatitis. 218

Capillary malformation/ arteriovenous malformation syndrome. 241

Junctional EB mitis (non Herlitz) with a new ITGB4 mutation. 242

Variable in size venous malformations. 245

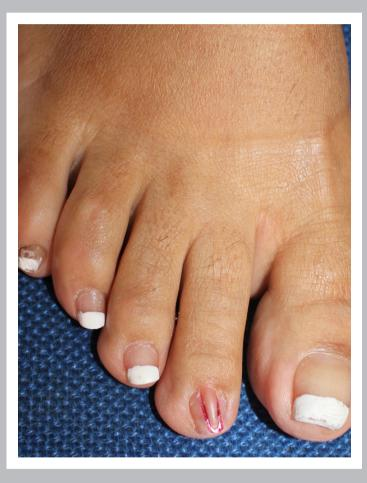

Rebound of infantile hemangioma treated with oral propranolol (Hemangiol®). 246

Rebound of superficial hemangioma after suspension of topical propranolol. 247

Melanocytic hyperplasia after burn due to electric heating pad burst. 248

Difficulties in the diagnosis of light spots. 249

Segmental vitiligo with confetti-like peripheral depigmentation. 250

Post-traumaticnailpterygium.252

Mastocytosis with small macules. 253

Congenital myofibroma in a newborn. 254

Acquired ungual fibrokeratoma. 256

POST-GRADUATE JOURNAL OF THE EUROPEAN SOCIETY FOR PEDIATRIC DERMATOLOGY ISSN 2281 - 9649



