

*Acral peeling / Epidermolysis bullosa simplex: differential diagnosis.* 68

*Anxious-depressive mood in parents of children with vitiligo.* 70

*Ophthalmic herpes zoster secondary to intrauterine varicella.* 79

*Clinical assessment of the nutritional status of term newborn at birth using CANSORE.* 82

*Hypohemo in superficial lymphangioma.* 113

*Ischemic precursor makes the diagnosis of ulcerated hemangioma easier.* 114

*Longitudinal melanonychia in children.* 116



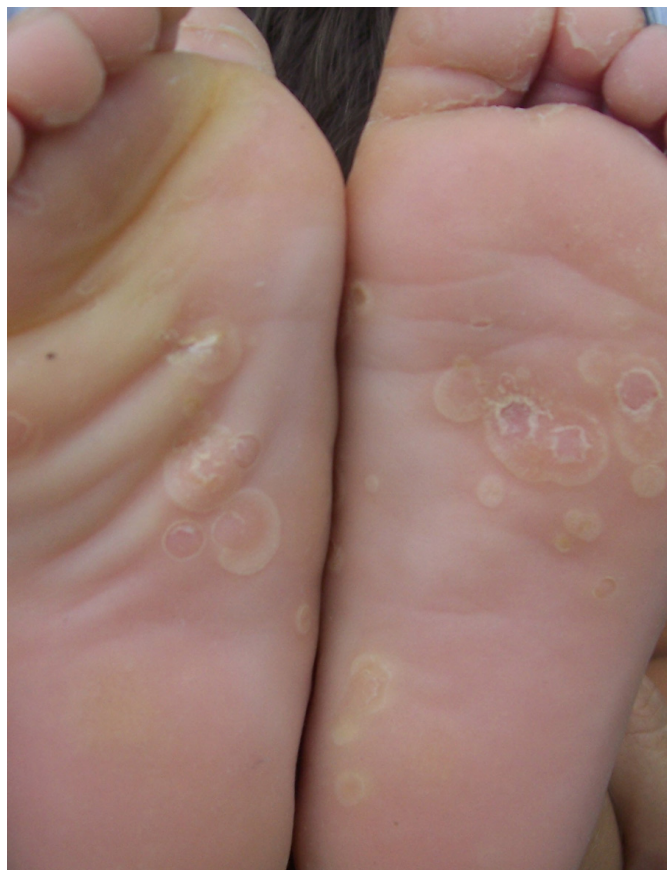

*NEVIL.* 117

*Primary zosteriform herpes simplex.* 118

*Scarlet fever-like outcomes in hand-foot-mouth.* 119

*Localized discoid lupus erythematosus.* 120

*Segmental lichen planus pigmentosus.* 122

*Alopecic aseptic nodule of the scalp.* 123

*Folliculitis decalvans.* 124

*Keratosis follicularis spinulosa decalvans.* 125

*Neonatal mastocytoma.* 126

*Hyperkeratosis of vertebral apophysis.* 128