

*Pachyonychia congenita 1/Chronic mucocutaneous candidosis.* 4

*Hypocalcemia in neonates undergoing phototherapy.* 6

*Hypermelanic sebaceous nevus reminiscent of melanoma.* 11

*Furuncular myiasis by Cordylobia anthropophaga. A pediatric case in Italy.* 15

*The importance of revised questionnaires for parental completion in Romanian atopic children.* 19

*Airborne contact allergy to methylisothiazolinone in a 5-year-old atopic child.* 29



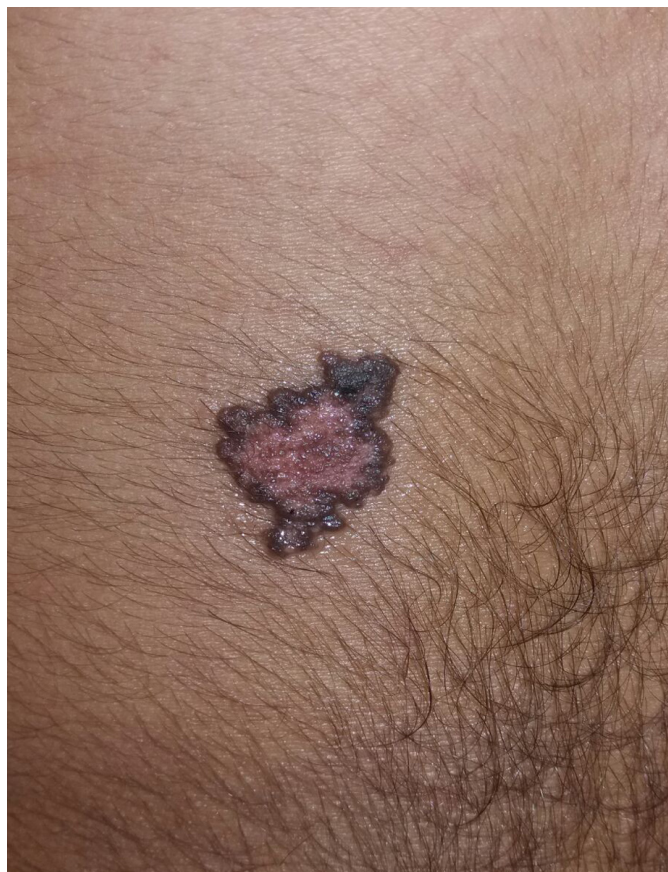

*Impact of acne on the quality of life: the result of a cross-sectional study among schoolchildren of Kaunas city, Lithuania.*32

*Congenital lingual melanotic macule.* 58

*Pachyonychia congenita.* 60

*Segmental hemangioma with soft tissue hypertrophy.* 61

*Eczema with secondary impetigo and double lymphangitis.* 62

*Acitretin heals pityriasis rubra pilaris but triggers itching.* 63

*Skin hyperpigmentation due to anticonvulsant drugs.* 64