

EUROPEAN JOURNAL OF

ped on line

PEDIATRIC DERMATOLOGY

*Erythema multiforme/
Perilesional polymorphic
dermatitis.* 132

*Dermoscope-guided exci-
sional biopsy in juvenile
xanthogranuloma.* 134

*Atopy patch test and speci-
fic IgE against chicken egg
white and egg yolk.* 138

Basidiobolomycosis. 143

*Possible protective role of
halo nevus in vitiligo.* 147

17th ESPD meeting. 168

*Partially involuting con-
genital hemangioma six-
teen years later.* 177

Familial poliosis. 178

*Dangers related to the
application of plaster on
melanocytic nevi.* 180



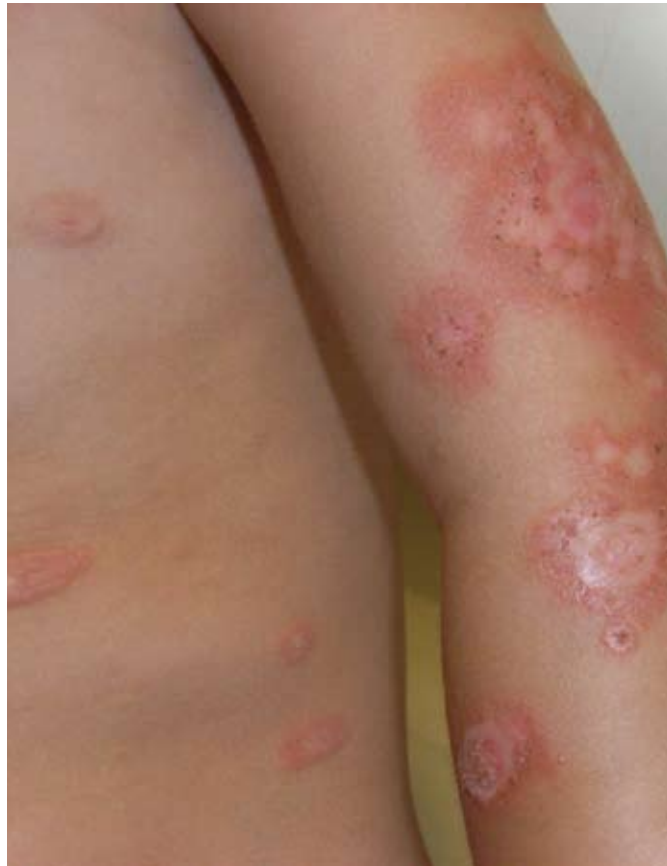

*Epidermal nevus with
hyperplasia in the arm-
pit.* 181

*Cystic hygroma after fif-
teen year follow-up.* 182

*Herpes zoster reminiscent
of herpes simplex.* 184

*Perilesional polymorphic
dermatitis after pyoder-
ma.* 186

*Ichthyosis-like outcomes
of possible atopic derma-
titis.* 188

*Congenital bilateral da-
cryocele.* 189

*Lip granulomatosis unvei-
ling Crohn disease.* 190

*Congenital vascular tu-
mor of difficult classifica-
tion.* 191

POST-GRADUATE JOURNAL OF
THE EUROPEAN SOCIETY FOR
PEDIATRIC DERMATOLOGY
ISSN 2281 - 9649



European
Society for
Pediatric
Dermatology

vol. 27,

3

2017