

*Urticaria with pseudoarthritis/Henoch-Schoenlein purpura.* 4

*Prepubertal melanoma.* 7

*Giant condyloma (Buschke-Löwenstein Tumor) in two children.* 21

*Solitary tumor with generalized flushing upon accidental irritation.* 24

*Mal de Meleda: a need for early recognition and intervention.* 27

*Nevus comedonicus following vaccination with the HPV vaccine.* 32

*That kind of new rays.* 36

*A baby girl with ocular dermoid and preauricular tragi.* 51

*To worry or not – Clinical assessment of a pigmented skin lesion in a 4-year-old girl.* 52



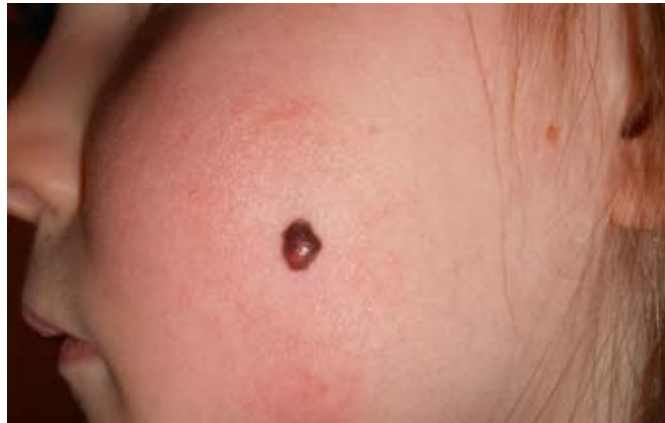

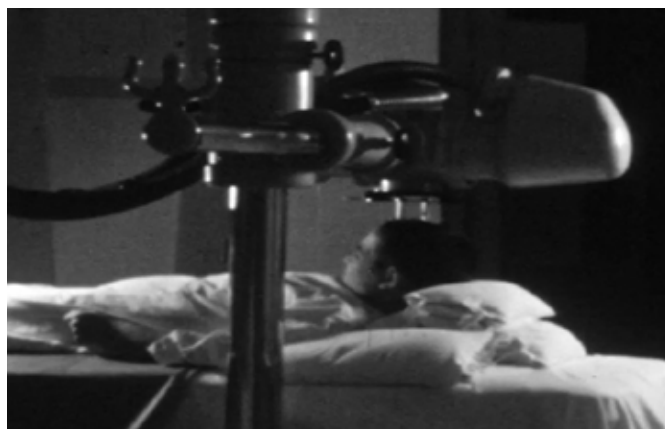

*Post-herpetic erythema multiforme.* 54

*Erysipelas on port-wine stain.* 55

*Diagnostic pitfalls in urticaria-angioedema syndrome.* 56

*Hemorrhagic urticaria with pseudoarthritis.* 57

*Acrocyanosis and propranolol.* 58

*Pityriasis rubra pilaris or follicular psoriasis?* 59

*Lichen aureus.* 60

*Perianal lymphangiectatic granulomatosis.* 61

*Primary cutaneous B cell lymphoblastic lymphoma.* 62

*Juvenile xanthogranuloma without xanthomization.* 64