

*Infantile hemangioma vs Congenital hemangioma.* 68

*Tricoscopy findings in tinea capitis. A rapid method of diagnosis.* 71

*Early-onset androgenetic alopecia: a clue to the diagnosis of trichorhino-phalangeal syndrome.* 75

*The utility and significance of minor criteria for diagnosis of atopic dermatitis.* 79

*Anticonvulsive hypersensitivity syndrome due to diazepam.* 87

*Atenolol and infantile hemangioma.* 90

*13<sup>th</sup> ESPD Congress. Free communications and posters.* 95

*Bathing suit ichthyosis.* 113

*Malalignment of the big toe nail in mother and child.* 114



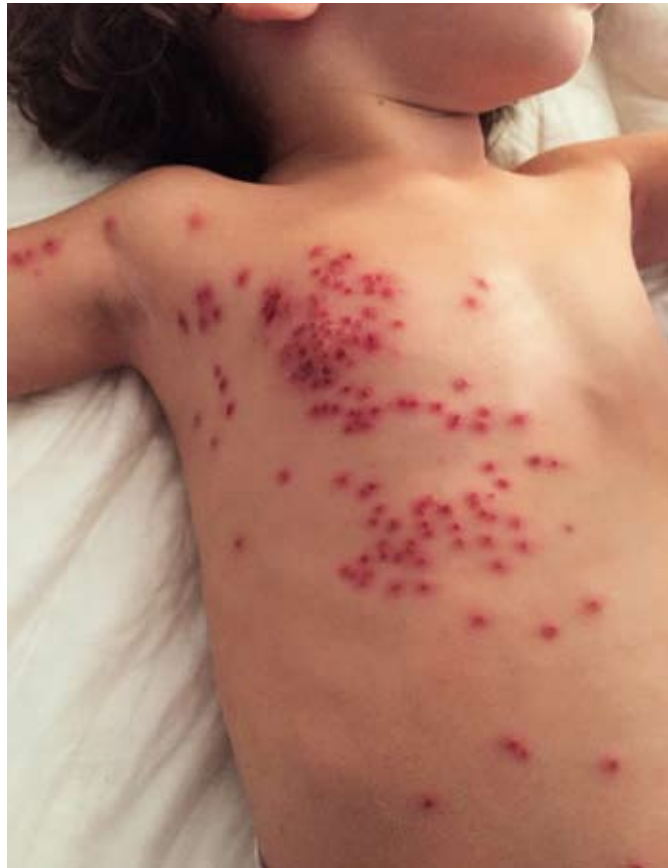

*Ecematous blaschkitis.* 115

*Multiple cutaneous circumscribed lymphangiomas.* 116

*Zosteriform herpes simplex followed by recurrent herpes simplex.* 118

*Cellulitis due to molluscum contagiosum.* 120

*Concomitant plane warts and molluscum contagiosum.* 122

*Erythema multiforme associated with varicella.* 123

*Familial, autosomal dominant chronic mucocutaneous candidiasis and fluconazole.* 124

*Recurrent superficial folliculitis of the buttocks.* 126

*Transient lymphedema due to intense physical activity.* 128