

EUROPEAN JOURNAL OF

# ped on line

PEDIATRIC DERMATOLOGY

*Molluscum contagiosum vs Superficial lymphangioma.* 4

*Bullous impetigo with sepsis.* 7

*A sporadic case of Carney complex.* 9

*Cardiofacialcutaneous syndrome.* 14

*Epidermolysis bullosa simplex with pyloric atresia and muscular dystrophy.* 17

*Clinical significance of platelet count in infantile atopic dermatitis.* 21

*Managements of the less common paraviral exanthems in children.* 25

*Acquired unilateral nevoid telangiectasia and acquired port-wine stain: one disease or distinct diseases?* 30

*Tibial dysplasia. A clue to the diagnosis of NF1.* 49



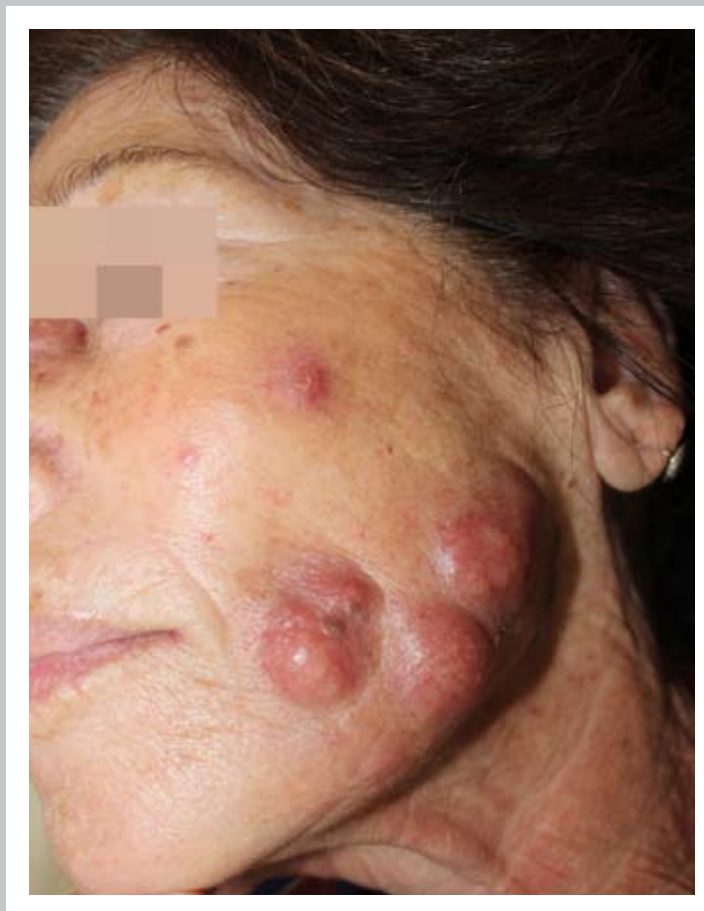

*Targetoid hemosiderotic melanocytic nevus.* 50

*Spontaneous regression of Reed nevus.* 51

*Sebaceous hyperplasia of the nasal mucosa in a newborn.* 52

*Dermatitis due to 10% potassium hydroxide.* 53

*Erythema ab igni.* 54

*Linear porokeratosis.* 56

*Androgenetic alopecia in a 9-old-year child.* 57

*A self-cutting teenager.* 58

*Bullous dermatitis of the right hemisoma in left-handed.* 60

*Leucotrichia and segmental vitiligo.* 61

*Melanoma within nevus spilus.* 62

*Pure cutaneous Rosai-Dorfman disease.* 63

POST-GRADUATE JOURNAL OF  
THE EUROPEAN SOCIETY FOR  
PEDIATRIC DERMATOLOGY  
ISSN 2281 - 9649



vol. 26, **1** 2016