

*Mastocytosis/Scabies.* 196

*Gianotti-Crosti syndrome due to Epstein-Barr virus infection.* 199

*Dermapedia.* 201

*Pachyonychia congenita type 1.* 205

*Langerhans cell histiocytosis.* 209

*Treatment with oral zinc sulphate of widespread plantar warts.* 215

*Gianotti-Crosti syndrome in children. Classification.* 218

*Trichoscopic findings of Monilethrix.* 241

*Different evolution of 3 infantile hemangiomas in the same subject.* 242

*Relations between dermal sinus, aplasia cutis and collar sign.* 244

*Perineal groove.* 245



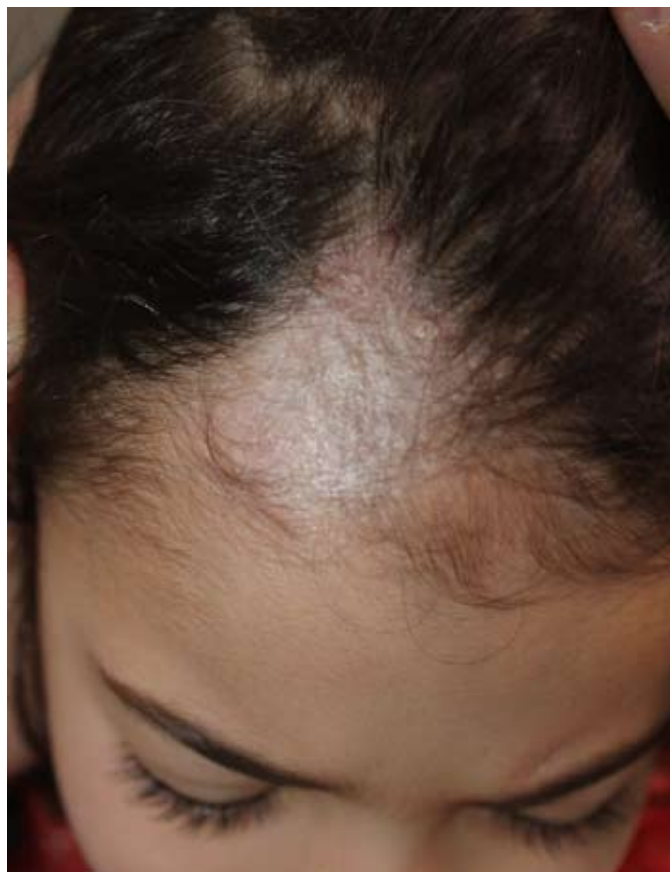

*Lipomatous nevus.* 246

*Zosteriform connective tissue nevus.* 247

*Nevus with central autoimmune depigmentation.* 248

*Physiological cutis marmorata.* 249

*Synchronous neonatal telogen effluvium in white and black.* 250

*Atopic dermatitis or Hyper IgE syndrome?* 251

*Disputed diagnosis of scabies.* 252

*Deep granuloma annulare.* 253

*Alopecia due to break dance.* 254

*Trichoteiromania in a 7-year-old girl.* 255

*Acquired cutaneous Langerhans cell histiocytosis.* 256