

EUROPEAN JOURNAL OF

ped on line

PEDIATRIC DERMATOLOGY

Chronic granulomatous disease/Idiopathic aseptic facial granuloma. 196

Juvenile pityriasis rubra pilaris with low C3 in a 5-year-old child. 199

Eruptive lobular hemangioma (pyogenic granuloma) in children. Analysis of 104 cases. 203

Epidermal nevus syndrome: an old syndrome with new associations. 210

Systematized verrucous epidermal nevus in a six-year-old girl. 213

Verrucous hemangioma and angiokeratoma circumscriptum neviforme. Variants of the same disease or separate entities? 217

Segmental neurofibromatosis. 241

Idiopathic digital clubbing with palmo-plantar pachydermia and hyperhidrosis. 242



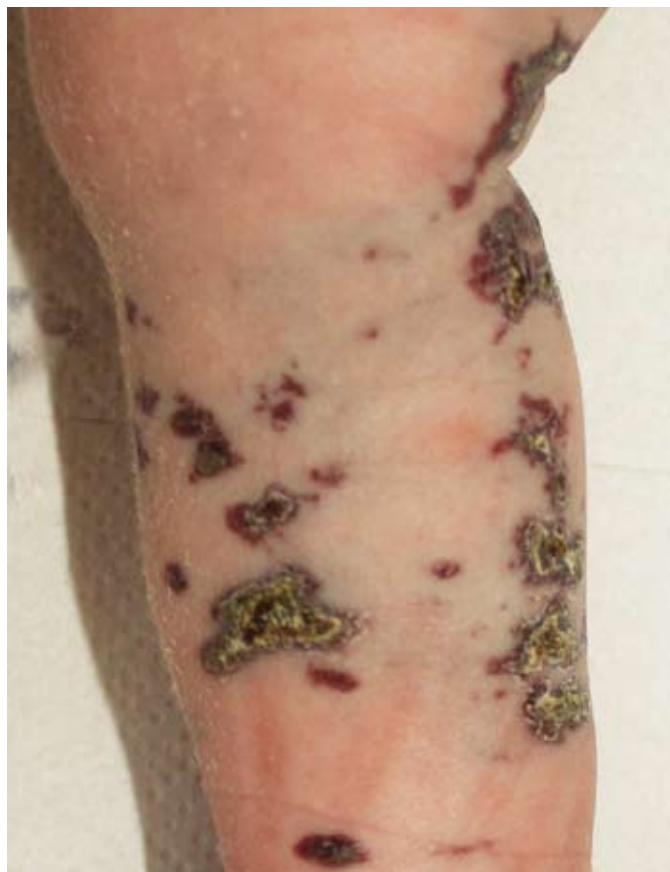

Estrilol in pregnancy and X-linked recessive ichthyosis. 243

Combined congenital melanocytic nevus arising on Mongolian spot. 244

Partial regression of nevus spilus and halo nevus. 246

Invisible at birth congenital melanocytic nevus. 247

Ulcus vulvae acutum. 248

Erysipelas of the face in an 8-year-old girl. 250

Alopecia areata in the newborn. 252

Idiopathic facial aseptic granuloma occurring simultaneously with chalazion. 254

Lightning burns and nerve pain. 255

Dermatitis artefacta. 256

POST-GRADUATE JOURNAL OF
THE EUROPEAN SOCIETY FOR
PEDIATRIC DERMATOLOGY
ISSN 2281 - 9649



vol. 24, **4** 2014