

*Neurofibromatosis 1/Idiopathic eruptive macular pigmentation.* 132

*Early onset, cold-induced lupus erythematosus panniculitis.* 135

*Atopic dermatitis in India: prevalence and correlation with personal and family history of atopic diseases.* 140

*Oral myiasis in a child with learning difficulties.* 145

*Changing epidemiology of infantile herpes zoster.* 148

*Skin markers of occult dysraphism.* 159

*Nevus anemicus and neurofibromatosis 1.* 177

*Hypotrichotic nevus associated with tuberous sclerosis.* 178

*Hypotrichotic nevus of the scalp with multiple lesions.* 179



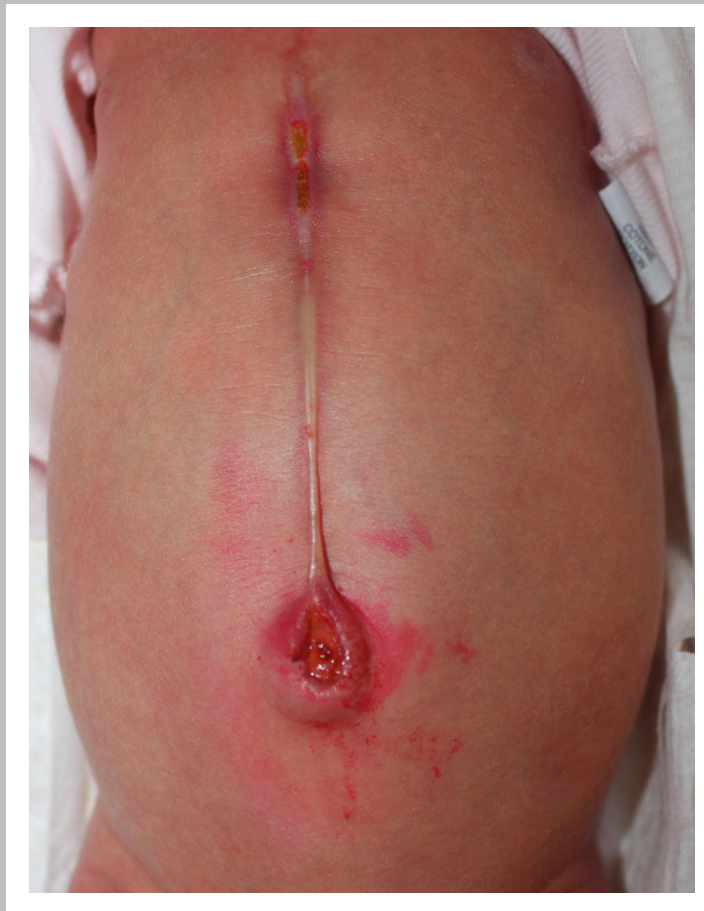

*Median xipho-umbilical aplasia cutis.* 180

*Hemangioma with growth inhibition by intermittent compression.* 181

*Woolly hair nevus associated with epidermal nevus of the scalp.* 182

*PseudoILVEN.* 183

*Halo nevus without halo.* 184

*Neonatal axillary hidradenitis.* 186

*Alopecia areata incognita of the hair line.* 187

*Granuloma annulare of the neckline.* 188

*Transversal leukonychia and Beau lines in an adult after hand-foot and mouth disease.* 189

*Psoriasis-Coxsackie.* 190

*Metastatic Merkel cell carcinoma.* 192